

A3AR Exhibition in Colon Carcinoma Lesion and Adjacent normal Tissue

Immunohistochemistry



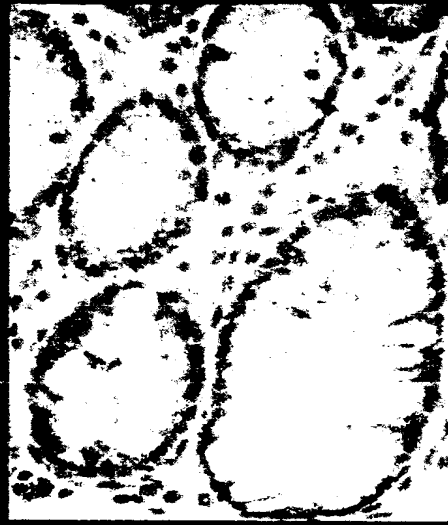

Normal



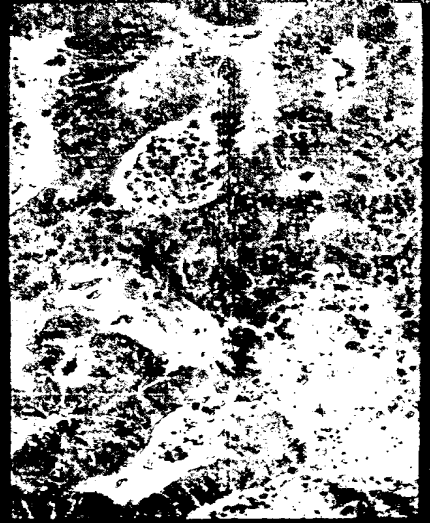

Tumor

Western Blot

Normal Tumor



Fig. 2

Fig. 3

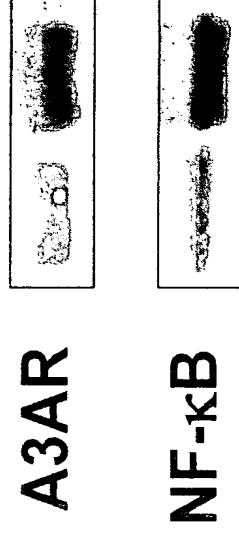

Fig. 4B

Fig. 4A



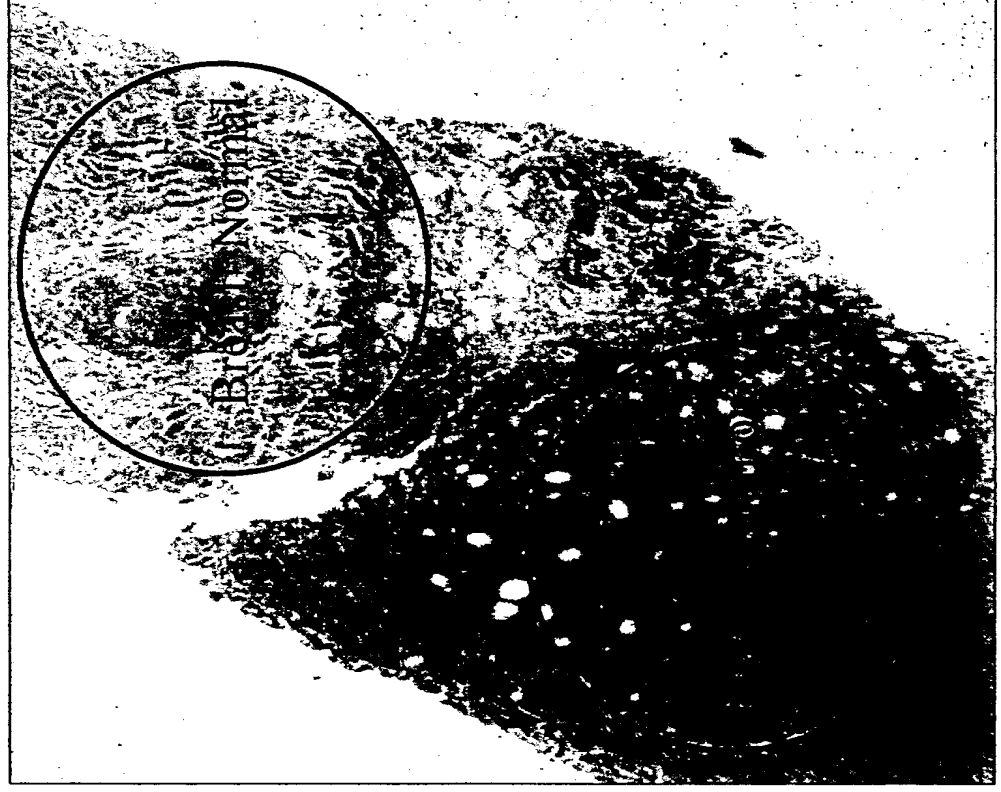

Fig. 5

Fig. 6

